

Primary Pulmonary Tuberculosis in Infancy With Respiratory Syncytial Virus Infection: A Case Report

Elie Choueiry^{a, b}, Carla El Haber^{b, d}, Sandy Diab^b, Paul Henry Torbey^{b, c}, Bernard Gerbaka^{a, b}

Abstract

A worldwide re-emergence of tuberculosis in infants has been observed during the last decade. Endothoracic tuberculosis predominates. However, few studies of infants with tuberculosis appear in the recent literature. As early diagnosis and treatment appear to prevent complications and reduce mortality, pediatricians should be alert for tuberculosis in infants with an atypical picture suggestive of infection. We report a 5-month-old Lebanese female infant, living in Abidjan, who presented first with non-productive cough treated as pneumonia without clinical improvement, and diagnosed later on as primary tuberculosis. This case highlights the rare presentation of tuberculosis in infancy and the co-infection of respiratory syncytial virus. We describe the features, clinical diagnosis, and management of this case.

Keywords: Tuberculosis; Infant; Respiratory syncytial virus; BCG

Introduction

The diagnosis of tuberculosis is more difficult in children, especially when symptoms are often subtle, chest images are less specific, standard sputum samples can rarely be collected, and children have lower bacterial loads, making mycobacterial recovery more difficult. Infants and young children are at much more risk of developing disseminated infection after primary tuberculosis and particularly tuberculous meningitis, which has the highest mortality rate. Child-to-child transmission is rare because of lower bacterial loads. Children usually acquire infection from infected parents or household contacts, so family and close contacts should always be screened [1].

Manuscript accepted for publication December 02, 2016

doi: https://doi.org/10.14740/ijcp261w

Case Report

The patient was a 5-month-old girl from first-degree consanguineous parents born by cesarean section at full term, living in Abidjan. She was admitted to neonatal intensive care unit (NICU) for 6 days for meconium aspiration. Vaccination was done at birth.

One week before her travel to Lebanon, she developed an isolated non-productive cough. A chest radiography was done (image not available) in Abidjan and showed upper left lobe pneumonia treated by amoxicillin/clavulanic acid 75 mg/kg/day and betamethasone 0.5 mg/kg/day for 5 days. The house-keeper also presented with episodes of productive cough not investigated. There was no other relevant history. Given worsening of cough despite treatment and aggravation of signs of respiratory distress, she was transferred to Lebanon where she was hospitalized at Hotel Dieu De France Hospital.

On physical exam, the infant was tonic and reactive, and showed no cervical, axillar or inguinal lymph nodes, no wheezing, and no hepatosplenomegaly. There were no signs of respiratory distress. All lab tests were normal. Mantoux skin test (5TU PPD) was positive and showed local induration of 20 mm with erythema. A chest radiography revealed parahilar and left lower lobe lung condensation (Fig. 1). Pulmonary computed tomography showed large left hilar lymphadenopathy, with central necrosis and multiple mediastinal lymph nodes in the paratracheobronchial region < 12 mm in

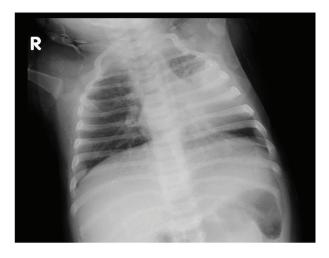

Figure 1. Hilar and lower left lung condensation.

^aPediatric Intensive Care Unit, Department of Pediatrics, Hotel Dieu De France Hospital, Beirut, Lebanon

^bDepartment of Pediatrics, Hotel Dieu De France Hospital, Beirut, Lebanon ^cPediatric Pulmonary Unit, Department of Pediatrics, Hotel Dieu De France Hospital, Beirut, Lebanon

^dCorresponding Author: Carla El Haber, Department of Pediatrics, Hotel Dieu De France Hospital, Bd. Alfred Naccache, Achrafieh, Lebanon. Email: Carla_haber@hotmail.com

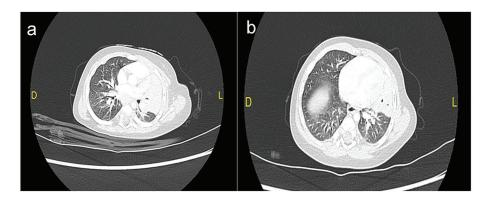

Figure 2. (a, b) Pulmonary computed tomography showing hilar and lower left lung condensation, big left hilar lymphadenopathy, multiples lymph nodes with central necrosis and multiples mediastinal lymph nodes in the paratracheobronchial region < 12 mm in diameter. No pleural or pericardial effusion was shown.

diameter. No pleural or pericardial effusion was shown (Fig. 2). Gastric fluid aspirates showed identification of *Mycobacterium tuberculosis* through Ziehl-Neelsen acid-fast stain and culture on Lowenstein-Jensen. Two days after admission, she developed fever and nasal aspirate was positive for respiratory syncytial virus. Lumbar puncture was negative for *M. tuberculosis*. Bronchoscopy, ophthalmologic exam and abdominal ultrasonography were advised but refused by the mother due to financial issues. The patient was treated with isoniazid 75 mg/day, rifampin 150 mg/day and pyrazinamide 200 mg/day for 6 months. Following discharge to Abidjan, the mother was taught to follow monthly at the out-patient clinic until completion of treatment. Investigation of family and contacts for tuberculosis was advised for her close contacts in Abidjan.

Discussion

In tuberculosis endemic areas such as South Africa, bacillus Calmette-Guerin (BCG) vaccination is given within days of birth. It protects against disseminated tuberculosis in young children, and significantly reduces the risk of tuberculosis by 50%. However, BCG vaccination provides incomplete protection against tuberculosis in infants [2, 3]. Infants have a 50% risk of disease following exposure through transmission from an infectious adult family member compared to less than a 5% risk of disease in older children. The course of tuberculosis in infants differs from older children and adults, because progressive primary disease is more frequently seen in young infants while pleural effusions are uncommon [4]. Miliary spread and meningitis are more common in infants than in older patients [5]. Children under 3 years old have a high mortality rate due in part to the diagnostic difficulty of tuberculosis, as well as the increased rate of progressive disease and central nervous system involvement [5, 6]. Clinical diagnosis of tuberculosis in an infant is challenging because infants may present with

non-specific findings such as reduced playfulness, fatigue, wheezing, non-remitting cough, failure-to-thrive or hepatosplenomegaly [7]. In infants who are more acutely ill, tuberculosis may be suspected on failure of first-line antibiotics [3]. Intradermal skin testing, the hallmark screening test for older children and adults, is less reliable in infants due to immature immune response. In our case, mild respiratory symptoms were present and Mantoux skin testing was positive. Communicable diseases and public health implications are also an important part of forensic pathology practice.

Conflicts of Interest

The authors have no conflicts of interest to disclose.

References

- Pavithra Logitharajah, Beate Kampamann. Tuberculosis in children. Student BMJ Archive. Accessed 3 June 2009.
- 2. Nelson LJ, Wells CD. Tuberculosis in children: considerations for children from developing countries. Semin Pediatr Infect Dis. 2004;15(3):150-154.
- 3. Hesseling AC, Rabie H, Marais BJ, Manders M, Lips M, Schaaf HS, Gie RP, et al. Bacille Calmette-Guerin vaccine-induced disease in HIV-infected and HIV-uninfected children. Clin Infect Dis. 2006;42(4):548-558.
- 4. Cruz AT, Starke JR. Clinical manifestations of tuberculosis in children. Paediatr Respir Rev. 2007;8(2):107-117.
- 5. Marais BJ. Tuberculosis in children. Pediatr Pulmonol. 2008;43(4):322-329.
- 6. Kinney HC, Thach BT. The sudden infant death syndrome. N Engl J Med. 2009;361(8):795-805.
- 7. Vallejo JG, Ong LT, Starke JR. Clinical features, diagnosis, and treatment of tuberculosis in infants. Pediatrics. 1994;94(1):1-7.